The Renaissance of the Vagina: From Dry to High

Dr Sharon Moss, Consultant Gynaecologist Women's Centre Beacon Hospital Saturday, September 28th 2024

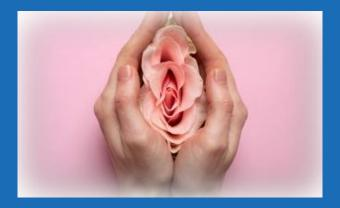



Internal use only by approved personnel. Unpublished Work © Beacon Hospital. All rights Reserved. In Strict Confidence.

THIS IS MODERN MEDICINE

The Birth of Venus – Sandro Boticelli 1485



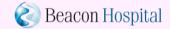

"These marbled statues represented a value – an idealized value – of male and female roles in society that codified a power dynamic and social order that

persists in so many ways today. It's such a gesture that seems thoughtless until you see it repeated over and over; it becomes clear it is intentional and deliberate, and the lasting effect erases feminine humanity. Even the most enlightened of us still have to unlearn cultural definitions of our sex that cast our vaginas as profane, obscene, ugly."

The lack of female genitals on statues seems thoughtless until you see it repeated - Syreeta McFadden : The Guardian 13th April 2015

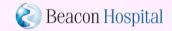

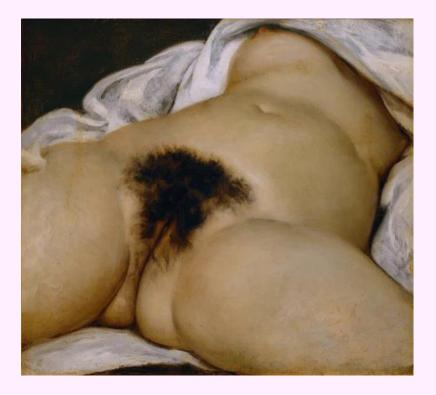

Origin of the World – Gustave Corbet (1866)

Iris – Auguste Rodin (1895)



The Great Wall of Vagina – Jamie McCarthy (2008)



"The vagina became this whole new place to shame women around because there's money to be made in shaming people."



Anatomy

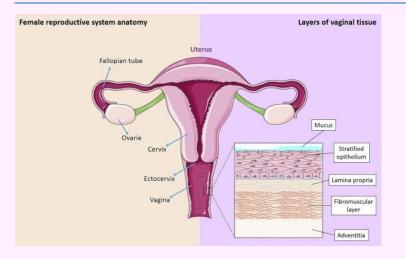

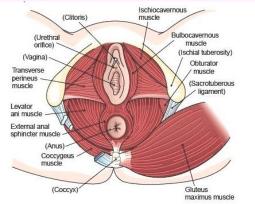

7 – 9cm fibromuscular tube

4 x layers epithelium lamina propria muscularis adventitia

Pelvic floor muscles surround adventitia ischiocavernosus bulbocavernosus transverse perinei levator ani

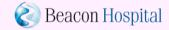

Function

MENSTRUATION SEXUAL REPRODUCTIVE IMMUNE DEFENCE Pubic symphysis Uterus Lumen Lymphoid cluster Cervix Vagina (birth canal) uterus Placenta AMF uterine lining Plasma Perineum Mucus Lactobacilli Glans clitoris Corpus Urethral opening Crus clitoris Bulb of vestibule

aginal opening

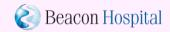

Vaginal Health

Normal pH = 3.8 to 4.5 = slightly acidic

Lactobacillus acidophilus

SELF CLEANING

Changes in odour and discharge

NORMAL VAGINAL FLORA 9% Bifidobacterium 9% Conditionally pathogenic Conditionally Cond

sexual intercourse hormonal changes including menopause medications pathology eg. infections

menstruation



and other bacteria)



Goop

JADE EGG

\$66.00

Used by women to increase sexual energy and pleasure, this nephrite jade stone helps connect the second chakra (the heart) and yoni for optimal self-love and well being. Please be sure to follow the instructions included with your egg.

Made exclusively for goop.

- Nephrite jade
- Length: 1.57", Width: 1.18"
- Eggs are pre drilled for string add-on; we recommend using unwaxed dental floss









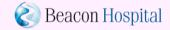

Development / Congenital Anomalies

Vaginal Atresia vs Agenesis

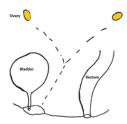

MRKH (Vaginal agenesis with varying degrees of uterine agenesis/hypoplasia)

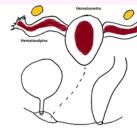

Cervicovaginal atresia (Vaginal and cervical agenesis with normal functioning uterus)

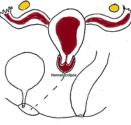

Distal vaginal atresia (Atresia of the distal vagina. Hematocolpos of the proximal vagina)

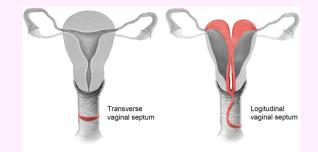

Vaginal Septae

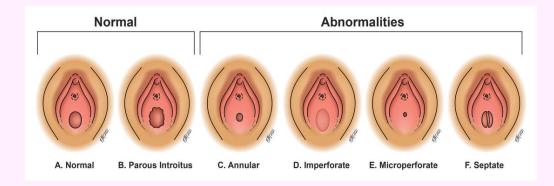

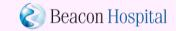

Prolapse

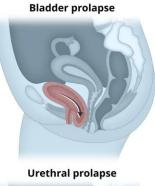

erema pones

Pelvic Organ Prolapse (POP)

Rectal prolapse

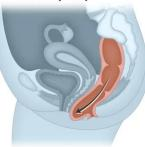

Uterine prolapse

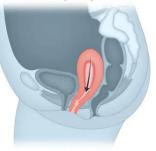

Small bowel prolapse

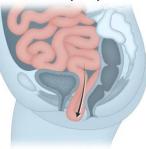

Vault prolapse

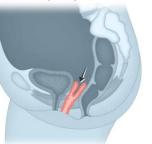

© IHH Healthcare Singapore



Neoplasia

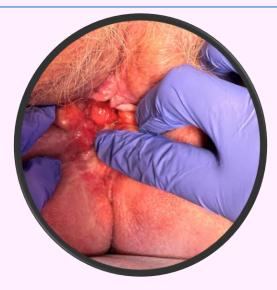

Vaginal cancer rare : 1-2% of genital tract cancers

Highest incidence in women > 75 years age

Approximately 15 cases PRIMARY vaginal cancer in Ireland per year

Squamous cell : 85-90% Adenocarcinoma : 7-10% Melanoma Sarcoma (mostly leiomyosarcoma) A precancerous condition called vaginal intraepithelial neoplasia (VAIN) that often has no symptoms Presence of the human papillomavirus (HPV), a sexually transmitted infection that can lead to the development of VAIN Tobacco smoking, which doubles your risk of vaginal cancer Radiotherapy to the pelvis increases your risk of vaginal cancer, however this is very rare.

If your mother was prescribed the synthetic hormone diethylstilboestrol (DES) during pregnancy (before 1971), you have an increased risk of vaginal cancer

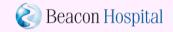

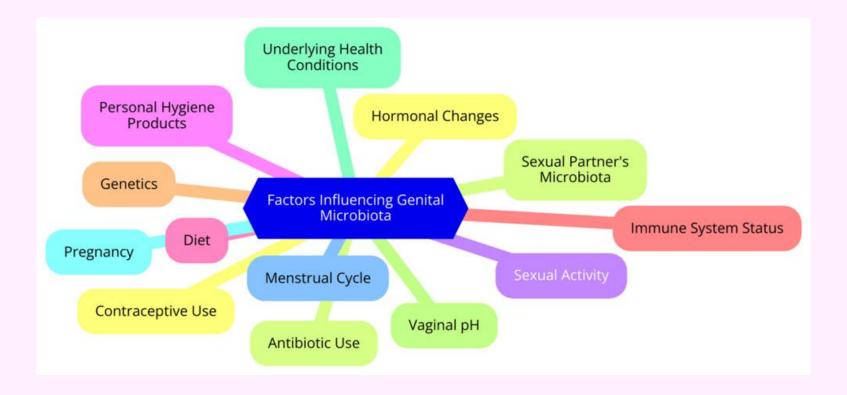

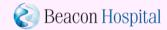

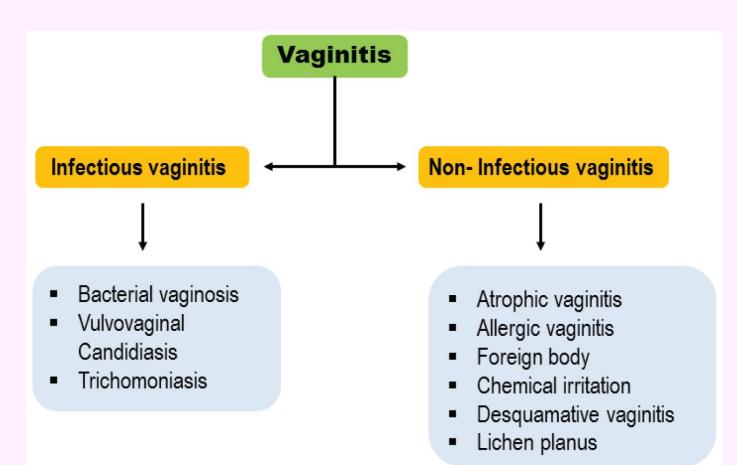



Atrophic Vaginitis

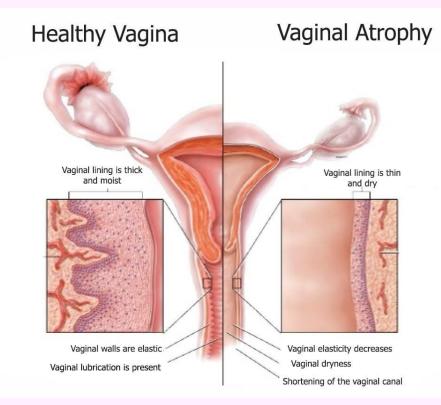



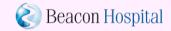



Non hormonal treatments water based lubricants vaginal moisturisers regular intercourse

Vaginal oestrogens Vagifem (oestradiol) Ovestin cream (oestriol) Estring



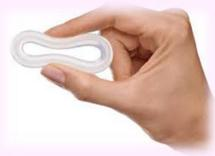





DHEA – dehydroepiandrosterone Prasterone 6.5mgs PV daily

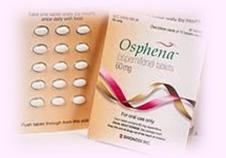

Ospemifene SERM 60mgs orally daily

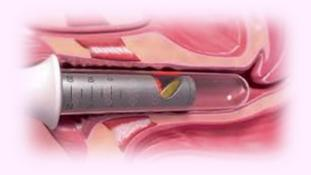

Laser treatment

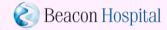

The Team



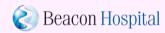

Thank you

